A SYSTEMATIC REVIEW ON INTERACTIONS AND EFFECTS OF VARIOUS DENTAL MATERIALS ON MAGNETIC RESONANCE IMAGING

Dr. Nirmalya Chatterjee *, Dr. Amrita Ghosh**

ABSTRACT

Magnetic Resonance Imaging(MRI) is a non invasive imaging procedure for hard and soft tissue lesions. It is very useful for patients with seizures, tumours, Temporomandibular jointdisorders and Cerebrovascular accidents. However in patients with pacemaker, neurostimulator, fixed metal prosthesis Magnetic Resonance Imaging is contraindicated as these devices may be dislocated or soft tissue burns may occur. In Magnetic Resonance Imaging of the head neck region various dental materials present in the area of interest may cause image artifact. In this systematic review of literature we aim to find out the effect of various dental materials on Magnetic Resonance Imaging and vice versa.

KEY WORDS

Magnetic Resonance Imaging, Dental Materials, Artifact, Metal prosthesis

ABOUT THE AUTHORS

* Assistant Professor, Department of Prosthodontics **Clinical Tutor Department of Conservative Dentistry & Endodontics Dr. R. Ahmed Dental College and Hospital, Kolkata, India

CORRESPONDING AUTHOR

Dr. Nirmalya Chatterjee Address: Eden Royale, Flat 3B, 1588 Nayabad Avenue, Kolkata-700094. Phone numbers: 9836094201 E-mail address: dr.nirmalya@rediffmail.com

INTRODUCTION

Magnetic Resonance Imaging (MRI) is a relatively modern non invasive, imaging modality for diagnosis in medicine and dentistry. It creates three dimensional images using a strong uniform static magnetic field and radio frequency pulses¹. This is advantageous over the two dimensional images of conventional radiographs using ionizing radiations. In the head neck region MRI is used to detect tumours, Temporomandibular Joint disorders, for seizures and cerebrovascular accidents as they provide high spatial resolution images of hard and soft tissue in various planes. However the presence of substances that can be magnetized in the study area results in MRI image distortion and other medical complications. Patients in whom MRI poses a high risk are individuals with biomedical devices and implants such as pacemaker, cochlear implants, neurostimulators, infusion pumps, fixed metal prosthesis and aneurysm clips. MRI is contraindicated in them as these devices may become nonfunctional resulting in life threatening situations, may be dislocated and soft tissue burns may occur. Various dental materials can also cause complications in MRI of head neck region as well. The susceptibility of dental materials to a magnetic field and their result on images has been sparsely studied and documented. Also material science does not report much about the effect of magnetic field over dental materials. This article tries to review systematically the effect of magnetic field over the dental materials used and their effect on the images produced.

METHODS

This study has been reported as per the PRISMA reporting guidelines (Fig1) PROSPERO at present does not accept scoping reviews, literature reviews or mapping reviews. So, the study could not be registered with PROSPERO.

The study was performed through the search engine PUBMED on international literature. Studies published from January 2000 to April 2022 were considered. The Medical subject headings used were: Effects and artifacts of dental materials on

MESH TERMS	<u>TOTAL RECEIVED</u> <u>PAPER</u>	<u>TOTAL SELECTED</u> <u>PAPER</u>
1. MRI and Dental Amalgam	32	9
2. MRI and Dental Crown	52	14
3. MRI and orthodontic bracket	46	19
4. MRI and titanium dental implants	29	10
5. MRI and composite resin	25	4
TOTAL	<u>184</u>	<u>56</u>

 Table 1- Search result obtained with various Mesh terms

MRI, MRI & dental amalgam, MRI & dental crown, MRI and orthodontic brackets, MRI and titanium dental implant, MRI and composite resin. The literature search was performed by two independent reviewers.

The inclusion criteria were English language publications, Reviews and Clinical research. Case reports, Research on MRI techniques to avoid artifacts, foreign language publications were excluded. Any disagreement regarding study eligibility was sorted through discussion. Only articles pertaining to dental materials were considered.

Table 1 shows the results obtained with various Mesh

Artifacts of dental materials on MRI' total articles

found were 41 among which 11 were relevant.

With a more direct search heading 'Effect and

Therefore finally 56+11=67 articles were included. Careful assessment revealed 12 articles to be repetition. So for final screening 55 articles were selected. After studying the abstract, full text of 15 articles were selected and after analysis one was rejected as it was not original. So 14 articles were extrapolated for this review along with their relevant references.

DISCUSSION

MRI and its mechanism

MRI creates images using a strong uniform static magnetic field and radio frequency pulses. Most MRI machines are large tube head shaped magnets that align atomic particles called protons present in the body especially soft tissues, which in turn produce signals through the induction of radio waves that are picked up by the receiver within MR scanner resulting in the creation of cross-sectional magnetic resonance (MR) images^{2,3}. The images are constructed from the rate of decay or relaxation of proton resonance in a plane longitudinal (T1 images) or transverse (T2 images) to the magnetic field plane.

	Materials presenting no detectable	Resin based sealer
Compatible	distortions and can be present in the tooth	Composites(3MESPE)
Compariole	distortions and can be present in the tooth	Glass Ionomer Cements
	of interest	Gutta percha
		Zirconium Oxide
Compatible I	Produces noticeable distortion but	Amalgam
		Composites (Ivoclar Vivadent)
	depending on application image may be	Gold alloy
	acceptable	Gold ceramic crown
	acceptable	Titanium alloy
		NiTi alloy wire
Non Compatible	Materials producing strong distortion	Cobalt chromium
	even when located far from imaging area	Stainless steel wires and brackets

Table 2- Classification of dental materials based on magnetic susceptibility^{7.40}

RESULTS

terms.

FIG-1: PRISMA FLOW CHART

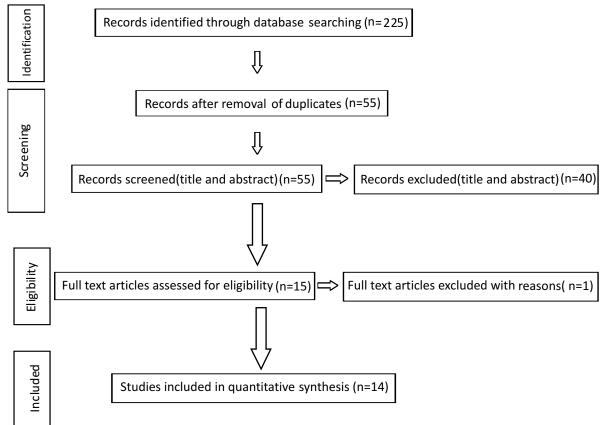

Based on magnetic field strength MRI machines may be LOW FIELD SCANNERS (0.23T-0.3T) or HIGH FIELD SCANNERS (1.5T to 3.0T). Compared to Earth's magnetic force (50μ T) a 3.0T scanner is 10.000 times more powerful. ULTRA HIGH FIELD SCANNERS (7.0T-10T) are also available and used for research purpose only⁴.

<u>Classification of Dental Materials according to</u> <u>their interaction in the magnetic field</u>

Magnetic susceptibility is an inherent property of matter originating from its electron structure and is the tendency of an article to attract magnetic lines of force⁴. Magnetic susceptibility artifacts occur at interfaces of substances with different magnetic susceptibilities. Spin dephasing and mismapping artifacts associated with frequency shifts cause signal loss over strong susceptibility gradients⁵. Based on magnetic susceptibility dental materials may be^{3,6-10}:-

Diamagnetic - Materials that are repelled by magnets Magnetic field lines are thinned or dispersed and they are least likely to cause an artifact. Eg:- Gold, Silver

Paramagnetic - Materials that are not very strongly attracted by magnets. Slightly magnetized when placed in a strong magnetic field and the magnetic field lines are somewhat concentrated on them. Less likely to cause an artifact. Eg:- Dental Amalgam

Ferromagnetic- Materials that are strongly attracted by magnets. Magnetic field lines are concentrated in

them. Causes definite MRI artifacts. Eg:- Stainless steel, Nickel. Chromium oxide, Cobalt, Rare earth magnets.

Types of Unwanted Effects

Interaction between the magnetic field and dental materials can cause the following unwanted effects:-

Artifact Formation - It is defined as the distortion of signal intensity or void that does not have any anatomical basis and do not faithfully represent the tissue components being studied^{11,12}. Artifact formation depends on magnetic susceptibility of the metal object causing the artifact, shape, size, position, orientation and number of objects, homogenicity of the alloy and MRI sequence and parameters used^{7,13}.

Radio frequency heating- Interactions between metallic objects in the human body and MRI can result in radiofrequency (RF) heating¹⁴. Oral mucosa can withstand temperature rise upto 10°C beyond which tissue injury can occur¹⁵. Studies have shown that there is relatively minor RF heating of dental casting material based prostheses under 3.0T MRI. However, orthodontic appliances exhibit heating therefore, a spacer might be required between the appliance and the oral mucosa or the wire should be removed from the bracket before MRI¹⁶.

Magnetically induced displacements- The powerful magnetic field of MRI system will attract the ferromagnetic objects towards the scanner at a very high velocity (projectile effect)¹⁷. This can cause discomfort or injury to individuals having ferromagnetic prosthesis. Miyata et al. found that the magnetically induced deflection force acting on ferromagnetic keepers was strong. However, they were cemented onto or cast to a dental prosthesis and the strength of the dental cement used for luting was sufficiently strong to prevent dislodgement¹⁸. So, the fixation of the ferromagnetic prosthesis must be checked before and after MRI due to the possibility of cement degradation.

Factors influencing unwanted effects are Magnetic susceptibility and magnetic permeability, Electrical conductivity of the dental material⁷, Tensile strength of the dental material¹³ and MRI imaging sequences.²⁰⁻²²

The greater the magnetic permeability of a material more is the magnetic field distortion (site of resultant artifact) it will produce^{3,13}. Thus alloy composition is important in creating artifacts in MRI. Other important factors include the size and shape of the metallic material as well as its position in the body⁸. MRI without artifacts is possible even in close proximity to dental materials (eg. Amalgam, titanium, precious metal alloys) when they have a low magnetic susceptibility. Unfortunately not all dental materials used currently meet this criteria of low susceptibility⁸.

 $\mu = 1+x \quad \{\mu = magnetic \text{ permeability}; x = magnetic susceptibility}\}$

Magnetic susceptibility is synonymous with magnetizability¹⁹. It is a measure of the extent to which a substance becomes magnetized when placed in an external magnetic field. The magnetization of a material is proportional to the applied field by a dimensionless constant which is magnetic susceptibility or magnetizability (x).

Artifacts in MRI imaging due to various commonly used dental materials

Orthodontic appliances: As found by Costa et al³ and other researchers 78% of MRI artifacts due to dental appliances is because of the various orthodontic attachments. Niti and stainless steel arch wires are used with stainless steel brackets and since nickel and chromium are both ferromagnetic they cause significant signal distortion. So where possible they should be removed prior to MRI scans. In case removal is not possible their bonds should be checked prior to scan, a non ferromagnetic wire may be placed to keep the brackets together and the plane of scan if possible should be altered to avoid these attachments²³.

Gorgulu S. et al² in their studies found that with regard to magnetic field interactions, brackets can be

considered "MR safe"; however, it would be safe to replace the wires before MRI. Casetta et al²⁴ however recommends removal of all stainless steel multibracket orthodontic appliances before cervical vertebrae, cervical region, paranasal sinuses, and head and neck MRI scans. The brain and temporomandibular joint region MRI should not require the removal of such appliances. Ceramic brackets with metal slots and titanium brackets do not always require removal prior to head neck MRI^{25,26}. It depends on the area of interest. If the oral cavity itself is under investigation, metal fixed retainers need to be removed²⁷. In all MRI scans of the head neck region stainless steel brackets have to be removed.

Dental Crowns: Can be made of Gold/Nickel Chromium/Metal Ceramic/Ceramic/Zirconia. Gold is diamagnetic but gold crown contains traces of ferromagnetic materials. According to Eggers et al.²⁸ even small amounts of a ferromagnetic substance can cause an extensive blank in the image. Abbaszadeh et. al.⁴ in their in vitro study had reported significant distortion due to gold in MRI scans. However, Costa et al³, in their study involving MRI scans of epileptic patients with dental devices found dental crowns generated little distortion of the image, only visible in the sagittal plane. Later Tymofiyeva et al⁷ classified gold and gold ceramics as MRI compatible.

Precious metal alloys, Nickel Chromium alloy and Cobalt chromium alloys used as metal copings for dental porcelain cause MRI artefacts the area of which increase with the strength of magnetic field²⁹. Metal ceramic crowns cause significant signal distortion due to the presence of nickel chromium or cobalt chromium metal copings.

MRI signal distortion is greatest when the material is within 10cm of the area of interest⁶. Therefore there will be little or no impact on image quality due to metal, metal ceramic or preformed metal crowns on MRI conducted in other parts of the body. Also MRI scans of regions other than head and neck are least likely to displace PFMC or other ferromagnetic dental prosthesis as they are distant to the oral cavity³⁰.

Cortes et al³¹ analyzed the impact of Nickel Chromium metal ceramic restorations and found a significant correlation between echo time and artefact area in gradient echo pulse sequence images and suggested that this can be compensated by setting optimized pulse sequences.

Preformed metallic crowns commonly used in paediatric dentistry contain austenitic stainless steel alloy which is the same as that for orthodontic brackets. So as long as they are securely attached they can be considered MRI safe³². However where required radiologists may ask for removal of dental restorations containing metal alloys.

Ceramic and Zirconia crowns have gained much popularity. They are considered as MRI compatible.

Xu et al ²⁹ found that artefacts due to Zirconia and casting ceramics were almost absent. But Klinke et al⁹ found that Zirconia frame work also caused artifacts like metal based materials on MRI of the lower midface. Infact they also proposed that ingredients like Ytterbium trifluoride, Ferric oxide and lanthanum oxide found on composites as coloring agents caused image disturbances in CT and MRI.

Post and Core- Similar to crowns post and cores composed of cobalt chromium alloy generated severe artifact. Gold palladium alloy post core and zirconia post core produced no effect. Titanium alloy post and cores produced mild artifacts³³.

Dental implants- Made of titanium, a paramagnetic material. Generally induces mild to moderate artifacts compared to other metallic prostheses due to the traces of ferromagnetic iron present⁹. It was observed by Costa et al³ that titanium implants caused artifacts in all planes resulting in severe blooming that hampered diagnosis but less than orthodontic appliances. Other authors^{28,34} however reported that titanium caused only minor artifacts and allowed good visualization. But implant restorations are combined with prosthesis abutments, screws and crowns in clinical settings creating a signal loss³⁵.

Hilgenfeld T et al³⁶ observed that precious metals and zirconia crowns are favourable in terms of low artifacts rather than non precious metal crowns when combined with titanium implants. Devge et al¹⁰ also found that implants caused minor artefacts that did not jeopardize scan evaluation. However magnet keepers attached to implants caused major artefacts and are recommended to be removed before MRI scan.

Dental Amalgam - Costa et al³ in their study found that no artifact in brain MRI is created due to dental amalgam restorations. Dental amalgam alloy has little influence on dental MRI as silver which is the primary component is a diamagnetic material³⁷. However MRI may not be safe for dental amalgam.

Shahidi et al³⁸ found that MRI led to the appearance of thermoelectromagnetic convection which is responsible for the enhancement of the diffusion process, grain boundary migration and vacancy formation resulting in microleakage. Therefore following MRI exposure marginal seal of amalgam restorations need to be checked. Studies have also found increased release of mercury from amalgam restoration following high field MRI³⁹.

<u>Tooth coloured direct restorative materials</u> - Glass ionomer cements produce no detectable distortion on MRI⁷. Composite resin may cause may cause some artefacts due to the presence of ferromagnetic material in the colouring agent⁷.

Endodontic material- Resin based sealers and Gutta percha produce no detectable distortions⁴⁰.

So based on magnetic susceptibility dental materials can be classified as shown in Table $2^{7,40}$:-

CONCLUSION

Within the scope and limitations of this review the following observations can be made:-

Zirconium oxide, Titanium alloy can be safely used in the oral cavity when MRI interference is concerned.

Orthodontic stainless steel wires and cobalt chromium based dental prosthesis need to be removed before head neck MRI

Composite, Amalgam, Glass Ionomer Cement, Gutta Percha can be considered MRI safe.

As maximum radiation loss occurs when the material is within a radius of 10 cm of the region of interest, careful consideration should be made by the clinician prior to requesting for removal of any dental appliance.

Further evidence based studies into modification of MRI sequences and techniques to best overcome the effect of dental materials in the oral cavity are required.

REFERENCES

1. Gray CF, Redpath TW, Smith FW, Staff RT. Advanced imaging: Magnetic resonance imaging in implant dentistry. Clin Oral Implants Res. 2003 Feb; 14(1):18-27. doi: 10.1034/j.1600-0501. 2003. 140103.x. PMID: 12562361.

2. Gorgulu S, Ayyıldız S, Kamburoglu K, Gokçe S, Ozen T. Effect of orthodontic brackets and different wires on radiofrequency heating and magnetic field interactions during 3-T MRI. Dentomaxillofac Radiol 2014; 43: 20130356.

3. CostaAL, Appenzeller S, Yasuda CL, Pereira FR, Zanardi VA, Cendes F. Artifacts in brain magnetic resonance imaging due to metallic dental objects. Med Oral Patol Oral Cir Bucal. 2009 Jun 1; 14(6): E278-82. PMID: 19300375.

4. Abbaszadeh, K., Heffez, L. B., & Mafee, M. F. Effect of interference of metallic objects on interpretation of T1-weighted magnetic resonance images in the maxillofacial region. Oral surgery, Oral medicine, Oral pathology, Oral radiology and Endodontics.2000; 89(6):759–765.

5. John N. Morelli, Val M. Runge, Fei Ai, Ulrike

Attenberger, Lan Vu, Stuart H. Schmeets, Wolfgang R. Nitz, and John E. Kirsch. An Image-based Approach to Understanding the Physics of MR Artifacts. RadioGraphics. 2011; 31:3: 849-866.

6. Mathew CA, Maller S, Maheshwaran. Interactions between magnetic resonance imaging and dental material. J Pharm Bioallied Sci. 2013 Jun; 5(Suppl 1):S113-6. doi: 10.4103/0975-7406.113309. PMID: 23946562; PMCID: PMC3722691.

7. Tymofiyeva O, Vaegler S, Rottner K, Boldt J, Hopfgartner AJ, Proff PC, Richter EJ, Jakob PM. Influence of dental materials on dental MRI. Dentomaxillofac Radiol. 2013; 42(6):20120271. doi: 10.1259/dmfr.20120271. Epub 2013 Apr 22. PMID: 23610088; PMCID: PMC3667526.

8. Starcuková J, Starcuk Z Jr, Hubálková H, Linetskiy I. Magnetic susceptibility and electrical conductivity of metallic dental materials and their impact on MR imaging artifacts. Dent Mater. 2008 J u n ; 2 4 (6) : 7 1 5 - 2 3 . d o i : 10.1016/j.dental.2007.07.002. Epub 2007 Sep 19. PMID: 17884157.

9. Klinke T, Daboul A, Maron J, Gredes T, Puls R, Jaghsi A, Biffar R. Artifacts in magnetic resonance imaging and computed tomography caused by dental materials. PLoS One. 2012; 7(2):e31766. doi: 10.1371/journal.pone.0031766. Epub 2012 Feb 22. PMID: 22384071; PMCID: PMC3285178.

10. Devge C, Tjellström A, Nellström H. Magnetic resonance imaging in patients with dental implants: a clinical report. Int J Oral Maxillofac Implants. 1997 May-Jun; 12(3):354-9. PMID: 9197100.

11. Harris TMJ, Faridrad MR, Dickson JAS. The Benefits of Aesthetic Orthodontic Brackets in Patients Requiring Multiple MRI Scanning. Journal of Orthodontics. 2006; 33(2):90-94. doi:10.1179/146531205225021465

12. Mathew CA, Maller S, Maheshwaran. Interactions between magnetic resonance imaging and dental material. J Pharm Bioallied Sci. 2013 Jun; 5(Suppl 1):S113-6. doi: 10.4103/0975-7406.113309. PMID: 23946562; PMCID: PMC3722691.

13. Fache JS, Price C, Hawbolt EB, Li DK. MR imaging artifacts produced by dental materials. AJNR Am J Neuroradiol. 1987 Sep-Oct; 8(5):837-40. PMID: 3118677; PMCID: PMC8334505.

14. Hu YY, Wei B. Research progress of the MRI artifacts produced by fixed partial dentures. Shanghai Kou Qiang Yi Xue. 2008 Aug; 17(4):441-3. PMID: 18784891.

15. Hasegawa M, Miyata K, Abe Y, Ishii T, Ishigami T, Ohtani K et al. 3-T MRI safety assessments of magnetic dental attachments and castable magnetic alloys. Dentomaxillofac Radiol. 2015; 44(6):20150011. doi: 10.1259/dmfr.20150011. Epub 2015 Mar 18. PMID: 25785821; PMCID: PMC4628403.

16. Hasegawa M, Miyata K, Abe Y, Ishigami T. Radiofrequency heating of metallic dental devices during 3.0 T MRI. Dentomaxillofac Radiol. 2013; 42(5):20120234. doi: 10.1259/dmfr.20120234. Epub 2013 Mar 21. PMID: 23520391; PMCID: PMC3635774.

17. Scott A. Huettel, Allen W. Song, and Gregory McCarthy. Functional Magnetic Resonance Imaging. 3rd Edition. Sinauer Associates Inc. OUP,USA. 2014.

18. Miyata K, Hasegawa M, Abe Y, Tabuchi T, Namiki T, Ishigami T. Radiofrequency heating and magnetically induced displacement of dental magnetic attachments during 3.0 T MRI. Dentomaxillofac Radiol. 2012 Dec; 41(8):668-74. doi: 10.1259/dmfr/17778370. Epub 2012 Apr 12. PMID: 22499128; PMCID: PMC3528202.

19. Schenck JF. The role of magnetic susceptibility in magnetic resonance imaging: MRI magnetic compatibility of the first and second kinds. Med Phys. 1996 Jun; 23(6):815-50. doi: 10.1118/1.597854. PMID: 8798169.

20. Lissac M, Metrop D, Brugirard J, Coudert JL, Pimmel P, Briguet A et al. Dental materials and magnetic resonance imaging. Invest Radiol. 1991 Jan;26(1):40-5. doi: 10.1097/00004424-199101000-00008. PMID: 2022452.

21. Bryll A, Urbanik A, Chrzan R, Jurczak A, Kwapińska H, Sobiecka B. MRI Disturbances Caused by Dental Materials. The Neuroradiology J o u r n a 1 . 2 0 0 7 ; 2 0 (1) : 9 - 1 7 . doi:10.1177/197140090702000101

22. Hilgenfeld T, Prager M, Heil A, Schwindling FS, Nittka M, Grodzki D et al. PETRA, MSVAT-SPACE and SEMAC sequences for metal artefact reduction in dental MR imaging. Eur Radiol. 2017 Dec;27(12):5104-5112. doi: 10.1007/s00330-017-4901-1. Epub 2017 Jul 11. PMID: 28698944.

23. Cross B, Beckett H. Unwanted effects. Br Dent J 2006;201:325

24. Cassetta M, Pranno N, Stasolla A, Orsogna N, Fierro D, Cavallini C et al. The effects of a common stainless steel orthodontic bracket on the diagnostic quality of cranial and cervical 3T- MR images: a prospective, case-control study. Dentomaxillofac Radiol. 2017 Aug;46(6):20170051. doi: 10.1259/dmfr.20170051. Epub 2017 Jun 21. PMID: 28452576; PMCID: PMC5606284.

25. Poorsattar-Bejeh Mir A, Rahmati-Kamel M. Should the orthodontic brackets always be removed prior to magnetic resonance imaging (MRI)? J Oral Biol Craniofac Res. 2016 May-Aug;6(2):142-52. doi: 10.1016/j.jobcr.2015.08.007. Epub 2015 Sep 15. PMID: 27195213; PMCID: PMC4862114.

26. Okano Y, Yamashiro M, Kaneda T, Kasai K. Magnetic resonance imaging diagnosis of the temporomandibular joint in patients with orthodontic appliances. Oral Surg Oral Med Oral Pathol Oral

Radiol Endod. 2003 Feb;95(2):255-63. doi: 10.1067/moe.2003.37. PMID: 12582369.

27. Beau A, Bossard D, Gebeile-Chauty S. Magnetic resonance imaging artefacts and fixed orthodontic attachments. Eur J Orthod. 2015 Feb;37(1):105-10. doi: 10.1093/ejo/cju020. Epub 2014 Jul 4. PMID: 24997025.

28. Eggers G, Rieker M, Kress B, Fiebach J, Dickhaus H, Hassfeld S. Artefacts in magnetic resonance imaging caused by dental material. MAGMA. 2005 May;18(2):103-11. doi: 10.1007/s10334-005-0101-0. Epub 2005 Mar 22. PMID: 15785943.

29. Xu Y, Yu R. Comparison of magnetic resonance imaging artifacts of five common dental materials. Hua Xi Kou Qiang Yi Xue Za Zhi. 2015 Jun;33(3):230-3 doi: 10.7518/hxkq.2015.03.003. PMID: 26281247; PMCID: PMC7030118.

30. Sumner O, Goldsmith R, Heath N, Taylor GD. The interaction and interference of preformed metal crowns on magnetic resonance imaging: a scoping review with a systematic methodology. Eur Arch Paediatr Dent. 2021 Dec;22(6):1023-1031. doi: 10.1007/s40368-021-00644-z. Epub 2021 Jun 11. PMID: 34115334; PMCID: PMC8629884.

31. Cortes AR, Abdala-Junior R, Weber M, Arita ES, Ackerman JL. Influence of pulse sequence parameters at 1.5 T and 3.0 T on MRI artefacts produced by metal-ceramic restorations. Dentomaxillofac Radiol. 2015;44(8):20150136. doi: 10.1259/dmfr.20150136. Epub 2015 Jun 18. PMID: 26084475; PMCID: PMC4628425.

32. Sumner O, Goldsmith R. Artefact or fiction? Br Dent J. 2019 Jul;227(2):71. doi: 10.1038/s41415-019-0580-4. PMID: 31350472.

33. Fang Y, Xin L, Qingyun M, Lu W, Ye S. Effect of oral alloy post and core on magnetic resonance imaging. Hua Xi Kou Qiang Yi Xue Za Zhi. 2014 D e c; 3 2 (6): 5 8 8 - 9 1. Chinese. doi: 10.7518/hxkq.2014.06.014. PMID: 25665427; PMCID: PMC7030705.

34. Knott PT, Mardjetko SM, Kim RH, Cotter TM, Dunn MM, Patel ST et al. A comparison of magnetic and radiographic imaging artifact after using three types of metal rods: stainless steel, titanium, and vitallium. Spine J. 2010 Sep;10(9):789-94. doi: 10.1016/j.spinee.2010.06.006. Epub 2010 Jul 8. PMID: 20619749.

35. Gao X, Wan Q, Gao Q. Susceptibility artifacts induced by crowns of different materials with prepared teeth and titanium implants in magnetic resonance imaging. Sci Rep. 2022 Jan 10;12(1):428. doi: 10.1038/s41598-021-03962-w. PMID: 35013440; PMCID: PMC8748466.

36. Hilgenfeld T, Prager M, Schwindling FS, Heil A, Kuchenbecker S, Rammelsberg P et al. Artefacts of implant-supported single crowns - Impact of material composition on artefact volume on dental MRI. Eur J Oral Implantol. 2016;9(3):301-308. PMID: 27722227.

37. Hinshaw DB Jr, Holshouser BA, Engstrom HI, Tjan AH, Christiansen EL, Catelli WF. Dental material artifacts on MR images. Radiology. 1988 M a r ; 1 6 6 (3) : 7 7 7 - 9 . d o i : 10.1148/radiology.166.3.3340777. PMID: 3340777.

38. SH Shahidi, PBronoosh, A-AAlavi, BZamiri, A-R Sadeghi, M-H Bagheri et al.Effect of magnetic resonance imaging on microleakage of amalgam restorations: an in vitro study. Dentomaxillofacial Radiology. 2009; 38:7: 470-474

39. Mortazavi SM, Neghab M, Anoosheh SM, Bahaeddini N, Mortazavi G, Neghab P et al. High-field MRI and mercury release from dental amalgam fillings. Int J Occup Environ Med. 2014 Apr;5(2):101-5. PMID: 24748001; PMCID: PMC7767616.

40. Chockattu SJ, Suryakant DB, Thakur S. Unwanted effects due to interactions between dental materials and magnetic resonance imaging: a review of the literature. Restor Dent Endod. 2018 Aug 30;43(4):e39. doi: 10.5395/rde.2018.43.e39. PMID: 30483463; PMCID: PMC6237727.